# The well differentiated papillary mesothelioma of the tunica vaginalis (WDPM) revisited. A proposal of a case.

# Marcello Filotico\*

Department of Pathologic Anatomy, Fondazione Card, Panico Az. Ospedaliera, Tricase, Italy

#### Abstract

Taking a cue from a personal observation, it was revisited on the basis of the clinical-pathological features the so-called Well-Differentiated Papillary Mesothelioma (WDPM) of the tunica vaginalis testis. A review of the literature shows that this neoplasm is less than 10% of the mesothelial tumors of the paratestis, that its course is unpredictable because recurrences and metastases may occur even many years after orchiectomy, so that the tumor can be classified among those with Uncertain Malignant Potential (UMP). Overall its prognosis, initially judged entirely favorable, with the accumulation of reports. It was proved to be more severe than that of lesions with similar morphology arising in the serous membranes. Its clinical presentation is often confused with a hydrocele. The histopathological differential diagnosis, on one hand, arises with Papillary Malignant Mesothelioma, the other with a papillary carcinoma Mullerian ovarian type. The literature does not report cases of asbestos-related WDPM.

Keywords: Papillary mesothelioma, Tunica vaginalis.

#### Introduction

In 1957 Barbera and Rubino [1] signaled for the first time the e xistence of a papillary lesion in the vaginalis tunica of testis. Th e microscopic description of the lesion was the following:

"There was a thin central core of connective tissue and a considerable branching of the processes, which became progressively thinner toward the periphery. The projections of the tumor showed considerable variation in size and shape. The free surface of the papillae was covered by a single layer of cells that varied (through transitional phases) from a columnar to a flattened shape, resembling endothelium). In some areas, the lining cells were polystratified, mainly where they resembled epithelium nuclei that were relatively large and uniform in shape. No mitoses were observed. There was no evidence of a basement membrane."

The authors reported the lesion with a mesothelial origin and called it Papillary mesothelioma of the Tunica vaginalis.

## **Case Report**

A man of 49 years old for about two months referred swelling of the left emiscrotum. For a suspect hydrocele underwent surgical eversion of the tunica vaginalis testis. Grossly, on the surface of the vaginalis a vegetanting lesionoccupying most of the excised area was observed. Some fragments were sampled for histopathological evaluation.

The specimens, formalin-fixed, paraffin-embedded were stained with hematoxylin-eosin. The microscopic evaluation showed a papillary broad-based proliferation implanted into the tunica vaginalis. The papillae were-constituted by a fibrovascular axis on which an epithelial lining single consisting of cubic, provided with a voluminous nucleus, was

implanted (Figures 1 and 2) that sometimes gave a mucosal serrated appearance (Figure 1D). Mitotic activity was absent a large number of psammoma bodies in various stage of evolution were present (Figure 3).

Accepted on July 8, 2018

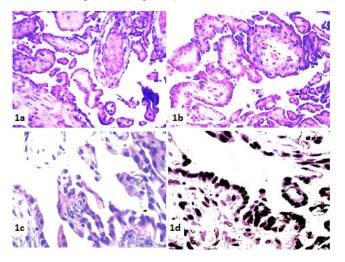

Figure 1: a-b) Papillary vegetations consisting of a fibrovscular axis covered a very low cuboidal mostratified mesothelium. c) Papillary fronds give rise to secondary papillary vegetations. d) The different height of covering elements gives to mestothelial lining a serrate appearance (H&E 40X).

Proliferation does not seem to infiltrate the vaginal tunic (Figure 3).

The immunophenotypic profile of the lining of the papillary axes expressed positivity for Calretinin, CKAE1-AE3, Vim, WT1 (Figure 4).

Based the morphological characteristics on and immunohistochemical profile diagnosis of "Well Differentiated Papillary Mesothelioma of Tunica Vaginalis (WDPM)" was formulated.

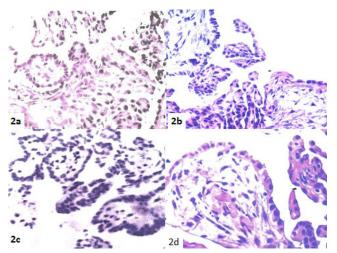

**Figure 2:** Details of papillary vegetations observed at higher magnification (H&E 60X).

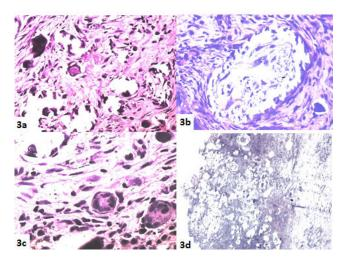

**Figure 3:** a-c) Psammoma bodies in various phomation phase. d) implant base of the tumor on the vaginalis tunica. No infilraction is detected (H&E 40X).

After the histopathological diagnosis, the patient underwent orchiectomy. 24 months after surgery he is still free from disease.

#### Discussion

At the time of Bàrbera and Rubino's report [1], there was among the big of the Pathology, a lively debate around the existence of the mesothelial proliferative lesions in the serous membranes and their characteristics; on one hand Stout [2] supported their existence. on the other hand Wills [3] denied them, believing that "pathological misdiagnoses of "endotheliomas" primarv or mesotheliomas" of frequently serous membranes have been made in cases of secondary disease from unrecognized primary growth elsewhere".

Knowing that the tunica vaginalis of the testis is an evagination of the peritoneal serosa following the descent of the testis from the abdominal cavity into the scrotum, many have speculated the possibility here they can originate malignancies to mesothelial histogenesis. In this connection it was debated the possible mesothelial origin of the so called Adenomatoid Tumor, thesis favored by Riopelle and Masson [4], while Stout favored the mesonephric origin proposed by Dixon and Moore [5].

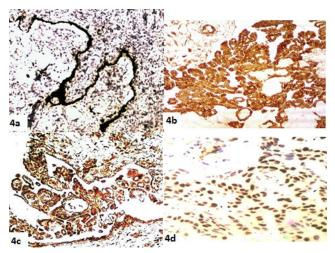

Figure 4: a) Calretinin. b) Cytokeratin. c) vimentin. d) WT1 (60X).

The disagreement on origin of Adenomatoid tumor found justification from the different morphology and biological behavior of these tumors compared to those arising in the serous membranes.

In their conclusions, the authors of the original report [1] underlined the difference between their observed lesions with so called adenomatoid tumors, point out. Also, the strong morphologic analogy with the lesion reported. 76 in the Fascicle" Tumors of Retroperitoneum, Mesentery and Peritoneum" of the first series of the Atlas of Tumor Pathology AFIP (1951) [6]., defined as "benign papillary mesothelioma found incidentally at operation" This lesion showed the morphologic characteristics of the tumor later called Well-differentiated Papillary Mesothelioma (WDPM) which typically occurs in the peritoneum of childbearing women, which is often an incidental finding during surgery, and pursue an entirely benign course [7,8].

In the paratestis are reported all types of periodontal lesions described in the pleural and peritoneal site, so it is not easy to extrapolate the lesions of the type we encountered. In a series of 11 cases of mesothelioma [9] five were epithelial and six biphasics. Among the epithelial, three were predominantly exophytic, papillary, well differentiated. The authors conclude "an aggressive natural history with a potential for late recurrence or metastasis of even well-differentiated tumors, suggesting the need for initial aggressive surgical treatment."

In 2010 Bisceglia [10] retrieved in the literature 223 cases of mesothelioma of paratestis.

Our research in PubMed lists 175 items devoted to "mesothelioma tunica vaginalis" for a total of 252 cases. In the title of these items the word "malignant" appears 124 times.

In a study of a small series of 8 cases of WDPM [11] with follow-up to an acceptable length in only 5, having observed a morphological continuum between these forms and frankly Malignant Mesothelioma (MM), it is suggested to consider these lesions with a low malignant potential (LMP), taking into account the very late appearance of recurrences or metastases.

Erdogan [12] in 2014 found in the English literature only 18 cases of WDPM of tunica vaginalis.

Entering in PubMed the request for WDPM of tunica vaginalis we have recorded 21 items for a total of 29 cases, 11 of which are considered benign, 2 frankly malignant and 16 with uncertain malignant potential (UMP) (Table 1).

Table 1: Cases of tunica vaginalis.

Author	Cases	Year	Reference
Bàrbera et al.	1	1957	[1]
Brimo et al.	8	2010	[11]
Erdogan S et al.	1	2014	[12]
Jaffe J, et al.	1	1978	[13]
Bandelier D	1	1981	[14]
Mikuz G et al.	1	1982	[15]
Cartwigt L.E.	1	1987	[16]
Chetty R	1	1992	[17]
Fujii Y et al	1	1993	[18]
XIAO SY et al.	1	2000	[19]
Butnor KJ et al	1	2001	[20]
Cabay RJ et al	1	2006	[21]
Tolhurst SR et al	1	2006	[22]
Chollett Y et al.	1	2008	[23]
Bisceglia M et al.	1	2010	[10]
Fukunaga	1	2010	[24]
Trpkov K et al.	1	2011	[25]
Chen X et al	2	2013	[26]
Manganiello et al	1	2014	[27]
Parcesepe P et al	1	2016	[28]
Tan WK et al	1	2016	[29]

From the literature it is evident that these lesions have been interpreted differently over the years. Following this finding it is interesting to know how much on this subject have been reported over time, those texts that pathologists have daily on their desk working from which they take their diagnostic

In the fascicle "Tumors of Male Sex Organs" of the First Series of Atlas of Tumor Pathology-AFIP(1952) there is no mention of this type of paratestis lesions. It Is mentioned, however, the adenomatoid tumor from which they are proposed, without convinction, numerous histogenetic hypotheses [5].

In the fascicle "Tumors of Male Genital System", of the second Series of Atlas of Tumor Pathology- AFIP (1973), in addition to Adenomatoid tumors, various types of Pararatestis mesotheliomas are reported, as purely papillary forms for which it is proposed a benign course [30].

In the fascicle Tumors of the Testis, Annexa, Spermatic Cord, and Scrotum of the third series of Tumor Atlas AFIP (1997), in the section concerning the Paratestis it states "that here the MM are predominantly epithelial, typically papillary or tubulo-papillary. Occasionally they resemble the so-called well-differentiated papillary mesothelioma of the peritoneum female". With regard to the prognosis they are textually express "even well-differentiated papillary tumors can be clinically malignant" [31].

Also in the Fascicle Tumor of Testis and Adjacent Structures of the fourth series of Tumor Atlas AFIP the opinion of malignancy of the WDPM of paratestis has been confirmed [32].

In WHO Classification of Tumours (2004) in the chapter on Tumours of Paratesticular Structures, there is a specific section dedicated to the benign mesothelioma that includes Multicystic Mesothelioma and WDPM. For the latter, however, it is recommended the qualification of borderline and rare more aggressive cases have been reported [33].

In WHO Classification of Tumours (2016) in the chapter on Tumours of Paratesticular Structures there is a specific section devoted to WDPM. The AA draw a distinction between the purely papillary forms and those with a more complex structure (with formation of tubules), although not invasive, for which is reserved the borderline qualification. At the purely papillary, after having ascertained the complete lack of invasiveness, it can be is attributed, "with greater confidence", a favorable prognosis [34].

From the examination of the literature appears that the WDPM tunica vaginalis represent less than 10% of mesotheliomas of paratestis and would show a substantially more aggressive behavior towards its counterpart arising in the peritoneum of childbearing women, considered quite benign. Perez Ordonez reports that "In the series of the British Testicular Panel and Registry only 4 out of 202 paratesticular neoplasms were accepted as examples of WDPM" [35].

Many studies, Daya and Caughney [36] Butnor et al. [25], Gateau-Salle et al. [37], Hoekstra et al. [38], in a total of 61 cases of WDPM in the pleura and peritoneum, in individuals of both sexes and of all ages, demonstrated substantially benign course of the neoplasia in these locations regardless of gender and age.

The main source of uncertainty lies in the difficulty to differentiate these lesions from the more differentiated forms of MM with prominent exophytic or papillary component in which; however, tubular formations and infiltrative phenomena of the paratestis structures are associated. These aspects are discriminating and should be thoroughly sought [22]. It is not unlikely that some cases of WDPM to particularly aggressive behavior were nothing but unrecognized MM.

Another challenging differential diagnosis is with the ovarian type of papillary Müllerian tumors which are reported in literature in a number of cases, not entirely irrelevant [39-52].

While the differential diagnosis of WDPM from MM is mainly based on morphologic criteria, that from papillary neoplasms of Mullerian type, ovarian-like, it is mainly based on immunohistochemistry [53].

**Table 2:** Differential immunophenotypic expression between the various papillary lesions of the paratestis (from amin, modified) [54].

	WT 1	CAL R	TROMBOM OD	CD 10	LEU M1	CE A	CK 7	СК2 0	CA 1 25
MAL.MESO TH	+	+	+-	+		-	+	-	
PAP. SERO US CA	+	+-	+-	+-	+-	+-			+
RETE/EPID Ca	-	+-	+-	+	+	+-			

In any cases of WDPM reported in literature asbestos exposure was indicated. Between 9 cases of mesothelioma of the tunica vaginalis reported by Meisenkno then with a prior exposure to asbestos, no case of WDPM was found (Table 2) [55].

### Conclusions

Our case presents the clinical, morphological and immunophen otypic features of а typical WDPM of the tunica vaginalis. The literature review ha shown that from S the morphologic point of view nothing substantial was added t the exhaustive 0 original description of Bàrbera and Rubino. In immunophenoty pic terms the tumor does not differ from similar histotypes arising in the serous membranes.

With regard to the prognosis the examination of the literature gives the impression of a greater severity compared with similar histotypes arising in the serous membranes, perhaps due to the difficulties of differential diagnosis with frankly malignant papillary lesions, for which it is reasonable to put WDPM of the tunica vaginalis between lesions of uncertain malignant potential (UMP) than among those with low malignant potential (LMP).

In the case that we studied, the absence of infiltrative phenomena and tubular formations should give us the expectation of a favorable outcome even if it is necessary to emphasize that follow-up time is still too short for this type of neoplasia. And the presence of psamomatous bodies, Is usually indicative of an unfavorable outcome. Therefore it can be concluded, that at the level of paratestis, with the exception of the adenomatoid tumor which, by morphology and behavior, represents a well-defined entity, WPM does not describe totally benign mesothelial neoplasms although it represents between them a peculiar variant.

### References

- 1. Barbera V, Rubino M. Papillary mesothelioma of the tunica vaginalis. Cancer. 1957;10:183-9.
- 2. Stout AP, George M. Himadi Solitary (localized) Mesothelioma of the pleura. Ann Sur. 1951;133:50-64.
- 3. Wills RA. Pathology of Tumours. Buttrrworts–London 1960, p. 185.
- 4. Masson P, Riopelle JL, Simard LL. Le Mesotheliome benin de la sphere genitale. Rev.Canad.de biol. 1942;1:720-51.
- Dixon FJ, Moore RA. Tumors of the Male Sex Organs; Atlas of Tumor Pathology, Sect. VIII, Fasc. 32. Washington DC Armed Forces Institute of Pathology. 1952; pp.127-36.
- Ackerman LV. Tumors of the Retroperitoneum Mesentery, and Peritoneum; Atlas of-Tumor Pathology. Sect. VI, Fasc. 23 & 24. Washington D.C. Armed Forces Institute of Pathology. 1954; pp. 100-9.
- 7. Foyle A, Al-Jabi M, McCaughey W. Papillary peritoneal tumors in women. Am J Surg Pathol. 1981;5:241-9.
- 8. Clarke JM, Helft P. Long-term survival of a woman with welldifferentiated papillary-mesothelioma of the peritoneum: a case report and review of the literature. J Med Case.
- 9. Jones MA, Young RH, Scully RE. Malignant mesothelioma of the tunica vaginalis. A clinicopathologic analysis of 11 cases with review of the literature. Am J Surg Pathol. 1995;19:815-25.
- Bisceglia M, Dor DB, Carosi I, Vairo M, Pasquinelli G. Paratesticular mesothelioma. Report of a case with comprehensive review of literature. Adv Anat Pathol. 2010;17:53-70.
- 11. Brimo F, Illei PB, Epstein JI. Mesothelioma of the tunica vaginalis: a series of eight cases with n certain malignant potential. Mod Pathol. 2010;23:1165-72.
- 12. Erdogan S, Acikalin A, Zeren H, et al. Well-differentiated papillary-mesothelioma of the tunica vaginalis: a case study and review of the literature. Korean J Pathol. 2014;48:225-8.
- Jaffe J, Roth JA, Carter H. Malignant papillary mesothelioma of tunica vaginalis testis. Urology. 1978;11:647-50.
- 14. Bandelier D, Duc J, Loosli H, Petropoulos P, Hahnloser P. Papillary mesothelioma of the left spermatic cord and tunica vaginalis. Helv Chir Acta. 1981;48:369-75.
- 15. Mikuz G, Höpfel-Kreiner I. Papillary mesothelioma of the tunica vaginalis propria testis. Case report and ultrastructural study. Virchows Arch A Pathol Anat Histol. 1982;396:231-8.
- 16. Cartwright LE, Steinman HK. Malignant papillary mesothelioma of the tunica vaginalis testes:cutaneous metastases showing pagetoid epidermal invasion. J Am Acad Dermatol. 1987;17:887-90.
- 17. Chetty R. Well differentiated (benign) papillary mesothelioma of the tunica vaginalis J Clin Pathol. 1992;45:1029-30.

- *Citation:* Filotico. The well differentiated papillary mesothelioma of the tunica vaginalis (WDPM) revisited. A proposal of a case. J Histol Cell Biol 2018;1(2):12.
- Fujii Y, Masuda M, Hirokawa M, Matsushita K, Asakura S. A case of benign mesothelioma of the tunica vaginalis testis]. Hinyokika Kiyo. 1993;39:89-92.
- 19. Xiao SY, Rizzo P, Carbone M. Benign papillary mesothelioma of the tunica vaginalis testis. Arch Pathol Lab Med. 2000;124:143-7.
- Butnor KJ, Sporn TA, Hammar SP, et al. Welldifferentiated papillary mesothelioma. Am J Surg Pathol. 2001;25:1304-9.
- 21. Cabay RJ, Siddiqui NH, Alam S. Paratesticular papillary mesothelioma: a case with borderline eatures. Arch Pathol Lab Med. 2006;130:90-2.
- 22. Tolhurst SR, Lotan T, Rapp DE, et al. Well-differentiated papillary mesothelioma occurring in the tunica vaginalis of the testis with contrala-teral atypical mesothelial hyperplasia. Urol Oncol. 2006;24:36-9.
- 23. Chollet Y, Hauser P, Da Silva T, et al. Prior Welldifferentiated papillary mesothelioma of the tunica vaginalis testis: imaging on Tc-99m heat-denatured red blood cell scintigraphy. J Clin Nucl Med. 2008;33:232-4.
- 24. Fukunaga M. Well-differentiated papillary mesothelioma of the tunica vaginalis: a case report-with aspirate cytologic, immunohistochemical, and ultrastructural studies. Pathol Res Pract. 2010;206:105-9.
- 25. Trpkov K, Barr R, Kulaga A, et al. Mesothelioma of tunica vaginalis of "uncertain malignant potential"-an evolving concept: case report and review of the literature. Diagn Pathol. 2011;6:78.
- 26. Chen X, Sheng W, Wang J. Well-differentiated papillary mesothelioma: a clinicopathological-and immunohistochemical study of 18 cases with additional observation. Histopathology. 2013;62:805-13.
- 27. Manganiello M, Cassalman C, Dugan J, Bennett N. Scrotal mesothelioma. Can J Urol. 2014;21:7163-5.
- 28. Parcesepe P, Sina S, Zanella C, Pancione M, Giuliani J, et al. Case Report of a Well-Differentiated Papillary Mesothelioma of the Tunica Vaginalis in an Undescended Testis With Review of Literature. Int J Surg Pathol. 2016;12.
- 29. Tan WK, Tan MY, Tan HM, Pathmanathan R, Tan WP. Well-differentiated-Papillary Mesothelioma of the Tunica Vaginalis. 2016. pii: 0090-4295:00006-6.
- Mostofi FK, Price Jr. EB. Tumors of MaleGenital System Atlas of Tumor Pathology, Second series, Fasc. 8. Washington, D. C. Armed Forces Institute of Pathology. 1973; pp.170-3.
- 31. Ulbright TM, Amin MB, Young RH. Tumors of the Testis, Adnexa, Spermatic cord and-Scrotum Atlas of Tumor Pathology, third series, Fasc. 16. Washington, D. C. Armed Forces Institute of Pathology. 1997;pp.247-53.
- 32. Davis CJ, Woodward PJ, Dehner LP, et al. In WHO Classification of Tumours. Tumours of the Urinary System and Male Genital Organs. Lyons. 2004; p.269.
- 33. Ulbright TM, Young RH. Tumors of testis andadjacent structures Atlas of Tumor Pathology, fourth series, Fasc.18.

Washington, D. C. ARPA. Silver Spring Md. 2013;pp. 331-7.

- 34. Barney DM, Agamy A, Amin MB, et al. In WHO Classification of Tumours. Tumours of the Urinary System and Male Genital Organs. Lyons. 2016;pp.246-8.
- 35. Perez-Ordonez B, Srigley JR. Mesothelial lesions of the paratesticular region. Semin Diagn Pathol. 2000;17:294-06.
- Daya D, McCaughey WT. Well-differentiated papillary mesothelioma of the peritoneum. A clinicopathologic study of 22 cases. Cancer. 1990;65:292-6.
- 37. Galateau-Sallé F, Vignaud JM, Burke L, Gibbs A, et al. Well-differentiated papillary mesothelioma of the pleura: a series of 24 cases. Am J Surg Pathol. 2004;28:534-40.
- 38. Hoekstra A, Riben M, Frumovitz M, et al. Well differentiated-papillary mesothelioma of the peritoneum: a pathological analysis and-review of the literature. Gynecologic Oncology. 2005;98:161-7.
- 39. Blumberg HM, Hendrix LE. Serous papillary adenocarcinoma of the tunica vaginalis of the testis with metastasis. Cancer. 1991;67:1450-3.
- 40. Becerra P, Isaac MA, Márquez B, et al. Papillary serous carcinoma of the tunica vaginalis testis. Pathol Res Pract. 2000;196:781-2.
- 41. Sánchez Bernal C, Báez Perea JM, Beltrán Aguilar V, et al. Mullerian-type papillary serous tumor: exceptional pathology of the testis. Report of a case and discussion. Urol Esp. 2000;24:256-9.
- 42. Dupré F, Zachar D, Choquenet C, et al. Apropos of 1 case of paratesticular papillary serous cystadenocarcinoma. Ann Pathol. 2001;21:63-6.
- 43. McClure RF, Keeney GL, Sebo TJ, et al. Serous borderline tumor of the paratestis: a report of seven cases. Am J Surg Pathol. 2001;25:373-8.
- 44. Tulunay O, Gögüş C, Baltaci S, et al. Clear cell adenocarcinoma of the tunica vaginalis of the testis with an adjacent uterus-like tissue Pathol Int. 2004;54:641-7.
- 45. Kurian RR, Prema NS, Belthazar A. Paratesticular papillary serous cystadenocarcinoma-a case report. Indian J Pathol Microbiol. 2006;49:36-7.
- Kurian RR, Prema NS, Belthazar A. Paratesticular papillary serous cystadenocarcinoma-a case report. Indian J Pathol Microbiol. 2006; 49:36-7.
- Maruyama H, Ohyama N, Hosokawa Y, et al. Serous borderline tumor of the paratestis. Pathol Int. 2008;58:311-6.
- Cohen MC, Shawis R, Evans C. Paratesticular mülleriantype papillary serous tumor in a child. Pediatr Dev Pathol. 2009;12:297-300.
- 49. Albino G, Nenna R, Inchingolo CD, et al. Hydrocele with surprise. Case report and rewiew of literature. Arch Ital Urol Androl. 2010;82:287-90.
- 50. Geramizadeh B, Farzaneh MR, Pakbaz S, et al. Testicular papillary serous cystadeno carcinoma: a rare case report and review of the literature Rare Tumors. 2011;3:e44.
- 51. Raza SA, Iturregui JM, Daley SM, et al. Paratesticular serous papillary borderline tumor.J Urol. 2014;192:552-3.

- 52. Narang V, Sood N, Garg B, et al. Paratesticular papillary serous cystadenocarcinoma: a are entity in Indian population. Indian J Pathol Microbiol. 2014;57:614-6.
- 53. Anchala PR, Dhir R, Parwani AV, et al. Immunohistochemical profile of paratesticularserous papillary adenocarcinoma and tunica vaginalis facilitates distinction from malignant mesothelioma. Int J Surg Pathol. 2011;19:692-8.
- Amin M. Selected problematic testicular and paratesticular lesions: rete tests neopasms and-pseudotumors, mesothelial lesions and secondary tumors. Mod Path. 2005;18:S131-45.
- 55. Meisenkothen C, Finkelstein MM. Asbestos exposure and malignant mesothelioma of the tunica vaginalis testis: Case

series and review of the literature. OA Case Reports. 2013;2:17.

#### \*Correspondence to

Marcello Filotico

Department of Pathologic Anatomy,

Ospedale Fond. Card. Panico,

Tricase (LE), Italy

E-mail: mfilotico@libero.it