Drug induced autoimmune hepatitis: a single center experience.

Yilmaz Bilgic^{1*}, Hakan Harputluoglu², Cengiz Yilmaz¹, Nese Karadag³, Yasir Furkan Cagin¹, Sami Akbulut⁴, Yüksel Seckin¹, Orkide Kutlu⁵, Oguzhan Yildirim¹, Murat Harputluoglu¹

Abstract

Objective: Many drugs such as minocycline, nitrofurantoin, halothane, non-steroidal anti-inflammatory drugs, anti TNF (Tumor Necrosis Factor) antagonists can induce the autoimmune hepatitis. Herein, we aimed to assess patients suffering from drug induced autoimmune hepatitis who were hospitalized with acute hepatitis like transaminase elevations to our clinic between 2009-2015.

Method: The patients were determined using simplified diagnostic criteria of the International Autoimmune Hepatitis Group.

Results: We determined 9 patients whose score were compatible with the diagnosis of Autoimmune hepatitis (AIH). Three patients were older than 50, and six patients were between 19 and 31. Seven of nine patients were female. The drugs thought responsible for AIH were as follows; ciprofloxacin alone, amoxicillin plus nimesulid, amoxicillin plus ornidazole, amoxicillin alone, a combined oral contraceptive pill plus a mixture of natural drugs, metronidazole plus dexketoprofen, ramipril plus metronidazole, levofloxacin alone and venlafaxine plus mianserin for each case. Five of nine patients had been followed up conservatively upon discontinuation of drug(s) and did not need any treatment during hospitalization and resolved spontaneously. Four patients received immunosuppressive treatment which was withdrawn in 3 of those 4 patients after 3 to 6 months upon remission without relapse.

Conclusion: Drug induced autoimmune hepatitis (DIAIH) can be presented with acute hepatitis of unknown etiology. Female sex seems to be a risk factor for DIAH. Treatment decisions should be given according to patient's clinical status and follow up at acute presentations. There can be no treatment need, but, when needed generally a short course of immunosuppressive treatment can be sufficient.

Keywords: Drug, Autoimmunity, Hepatitis.

Accepted on January 20, 2017

Objective

Autoimmune hepatitis (AIH) is an inflammatory liver disease that predominantly affects women and is characterized by hypergammaglobulinaemia, circulating autoantibodies, interface hepatitis on liver histology, and a favourable response to immunosuppression [1]. AIH may present with a variety of clinical manifestations, ranging from asymptomatic disease to fulminant liver failure. Early diagnosis is important in all instances because the disease can be highly responsive to immunosuppressive therapeutic options. Left untreated, the disease is associated with high morbidity and mortality [2]. The pathogenesis of AIH postulate an environmental agent that triggers a cascade of T-cell-mediated events directed at liver antigens in a host genetically predisposed to this disease,

leading to a progressive necroinflammatory and fibrotic process and ultimately cirrhosis in the liver. Environmental agents assumed to induce AIH have not been delineated, but viruses, certain drugs and herbal agents may lead to AIH [3]. Drug induced autoimmune hepatitis (DIAIH) has been reported to be caused by several drugs. Minocyline, nitrofurantain, halothane, tienciclic acid, dihydralazine, methyldopa, ornidazole, alpha and beta interferon, statins, fibrates and anti-TNF α agents are the examples of reported drugs that may induce AIH [3-5]. AIH is a clinicopathological diagnosis and for an objective diagnosis scoring systems are used. In 1993, the International Autoimmune Hepatitis Group published first scoring system for AIH [6] with a revision released in 1999 [7]. A simplified scoring system was published in 2008 [8],

¹Department of Gastroenterology, Inonu University, Malatya, Turkey

²Department of Medical Oncology, Inonu University, Malatya, Turkey

³Department of Pathology, Inonu University, Malatya, Turkey

⁴Department of General Surgery, Inonu University, Malatya, Turkey

⁵Department of Internal Medicine, Inonu University, Malatya, Turkey

which was subsequently vetted and shown to have high specify [2].

We aimed to assess DIAIH cases that presented with acute hepatitis of unknown etiology or elevated transaminese levels to our hospital between 2009-2015, and also wanted to evaluate treatment need and the prognosis of these cases.

Materials and Methods

We searched the databases of Department of Gastroenterology, Inonu University Faculty of Medicine from January 2009 to August 2015 for the hospitalized patients who had a possible diagnosis of DIAIH. Patients who presented with acute hepatitis like transaminases elevations and had been searched for etiology of liver disease and had a diagnosis of DIAIH confirmed with liver biopsy were included in the study. Acute hepatitis like transaminase elevation was defined as alanine transferase (ALT) and/or aspartat transferase (AST) greater than 5 times the upper limit of normal in patients without chronic liver disease history. Only the patients whose prior drug history use were at least 7 days in previous 3 months and those patients whose gamma-globulin or IgG levels were elevated and autoantibodies for AIH [antinuclear antibody (ANA), smooth muscle antibody (SMA), Liver Kidney Microsomal(LKM), soluble liver antigen/liver pancreas (SLA/ LP)] were positive were selected. Those patients that had positive viral serologies for hepatitis A, B, C, D, E, Cytomegalovirus (CMV), Epstein-Barr virus (EBV), Herpes simplex virus (HSV) or anti-mitochondrial antibody (AMA), anti-neutrophil cytoplasmic antibody (ANCA) positivity were excluded. Also the patients whose metabolic liver disease parameters (alpha 1 antitrypsin, ferritin, transferrin saturation, ceruloplasmin and serum/urinary copper levels) were abnormal and the patients with vascular liver diseases such as Budd-Chiari syndrome, biliary obstruction or alcohol consumption history were excluded.

The patients were retrospectively scored according to simplified diagnostic criteria of International Autoimmune hepatitis Group (SDCIAG). SCIAG includes autoantiboies, IgG or gamma-globulin level, liver histology, absence of viral hepatitis (Table 1). The patients whose score were ≥ 6 were included in the study. According to SDCIAG, a score of 6 means probable AIH and a score of ≥ 7 means definite AIH.

Table 1. Simplified diagnostic criteria of the International Autoimmune Hepatitis Group.

Feature/parameter	Discriminator	Score
ANA or SMA+	≥ 1:40	+1
ANA or SMA+	≥ 1:80	+2
or LKM+	≥ 1:40	+2
or SLA/LP+	Any titer	+2
IgG or γ-globulins level	>upper limit of normal	+1
	>1.1x upper limit	+2

	histology		Compatible with AIH	+1
hepatitis is a necessary condition)			Typical of AIH	+2
			Atypical	0
Absence	e of viral he	oatitis	No	0
			Yes	+2

ANA: Antinuclear Antibody; SMA: Smooth Muscle Antibody; LKM: Liver Kidney Microsomal; SLA/LP: Soluble Liver Antigen/Liver Pancreas; AIH: Autoimmune Hepatitis. Probable AIH: a total score of 6, Definite AIH: a total score of ≥ 7

The drug(s) that the patients used at least 7 days at presentation or at least 7 days in the previous 3 month were recorded. The patients using ≥ 3 drugs were not included in the study.

Liver biopsy specimens of selected patients were re-evaluated systematically according to the hepatitis scoring system by Ishak et al. [9]. The patients whose previous liver biopsy findings were compatible or typical for AIH were included in the study. In order to accept typical for AIH, each of the following features had to be present in liver histology, namely; interface hepatitis, lymphocytic/lympoplasmacytic in portal tracts and extending into the lobule, emperipolesis (active penetration by one cell into and through a larger cell), and hepatic rosette formation. Chronic hepatitis with lymphocytic infiltration without all the features considered typical was accepted as compatible liver histology for AIH. Patient records reviewed for any treatment need during hospitalization and status of treatment during outpatient follow ups.

Results

We determined 9 patients whose score were compatible with the diagnosis of DIAIH according to SDCIAG. Three patients were older than 50, and six patients were between 19 and 31. Seven of nine patients were female (77.8%). The patients had been generally presented with symptoms of malaise, abdominal pain, nausea, vomiting and icterus. The patients were found to have acute hepatitis of unknown etiology upon admission to our clinic or as the referred patients due to elevated transaminases. Transaminases levels of patients were greater than 5 times upper limit of normal, and mostly greater than 10 times. ALP and GGT levels were not elevated prominently. Prothrombin times of the patients were found to increase between 14, 1 and 67 seconds. There were marked increases in bilirubin levels of most patients. The drugs thought responsible for AIH were as follows; ciprofloxacin alone, amoxicillin plus nimesulid, amoxicillin plus ornidazole, amoxicillin alone, a combined oral contraceptive pill plus a mixture of natural drugs, metronidazole plus dexketoprofen, ramipril plus metronidazole, levofloxacin alone and venlafaxine plus mianserin for each case. Six patients were found positive for ANA, and three patients found positive for ASMA. Histopathological findings of 3 patients were typical and 6 patients were compatible for AIH (Figures 1 and 2). Five of nine patients (55.5%) had been followed up conservatively upon discontinuation of drug(s) and did not need any treatment during hospitalization and resolved spontaneously. Four patients received immunosuppressive treatment that was started during hospitalization and the treatment was withdrawn

in 3 of those 4 patients after 3 to 6 months upon remission without relapse. One patient is still using corticosteroid plus azathiopirin. The demographic and clinicopathologic characteristics of patients are presented in the Tables 2 and 3.

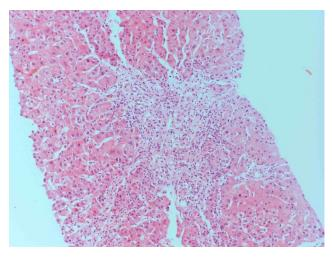

Figure 1. Prominent Interface hepatitis associated with predominantly lymphoplasmacytic portal inflammation (Patient number 1, typical for AIH, Hematoxylin-eosin, \times 200).

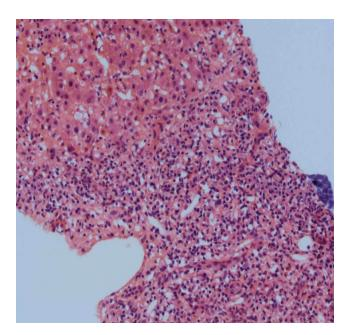

Figure 2. Interface hepatitis, portal lympocytic infiltration, but, not with fulfilling features of typical AIH. (Patient number 2, compatible for AIH, Hematoxylin-eosin, × 200).

Table 2. Demographic properties and initial laboratory tests of the patients.

Patient No	Age	Sex	ALT	AST	ALP	GGT	Bilirubins (total -direct)	Prothrombin time
1	66	М	984	1189	151	283	18,7 - 14,2	14,1
2	20	F	623	521	151	283	20,6 - 12,7	36
3	19	F	2046	1440	185	121	10,8 - 7,89	15,2
4	20	М	2236	4077	161	203	30,3 - 23,9	17,1
5	26	F	468	372	187	19	10,1 - 7,9	29,6
6	31	F	1458	1611	129	76	6,7 - 1,3	14,1
7	51	F	367	333	228	183	17,3 - 14,8	13,7
8	23	F	362	498	158	44	13,9 - 1,6	67
9	56	F	109	243	174	114	3,17 - 2,44	23,3

M: Male; F: Female; ALT: Alanine Transaminase; AST: Aspartate Transaminase; ALP: Alkaline Phosphatise; GGT: Gamma Glutamyl Transpeptidase

Table 3. Drug(s) responsible for AIH, autoantibodies, AIH scores, liver histology types and treatment status of the patients.

Patient No	Drug(s)	IgG	Antibody (titer)	AIH Histology	AIH score	Initial tx	Current status of tx
1	Ciprofloxacin	22,1	ANA (1/160)	Typical	8	No	No
2	Amoxicillin plus Nimesulid	17,1	ANA (1/80)	Compatible	6	CS+AZT	CS+AZT
3	Amoxicillin plus Ornidazole	17,7	ASMA (1/80)	Compatible	6	No	No
4	Amoxicillin	18,5	ANA (1/160)	Typical	7	Cs	No
5	COCP plus	23,4	ANA (1/80)	Compatible	7	No	No

natural drugs

6	Metronidazole plus Dexketoprofen	20,2	ASMA (1/320)	Compatible	7	No	No
7	Ramipril plus Metronidazole	19,4	ANA (1/160)	Typical	8	CS+AZT	No
8	Levofloxacin	22,3	ANA (1/80)	Compatible	7	CS+AZT	No
9	Venlafaxine plus Mianserin	24	ASMA (1/80)	Compatible	7	No	No

ANA: Antinuclear Antibody; ASMA: Anti-Smooth Muscle *Antibody*; AIH: Autoimmune Hepatitis; COCP: Combined Oral Contraceptive; No: No treatment; TX: Treatment; CS: Corticosteroids; AZT: *Azathioprine*

Discussion

The etiology of AIH is uncertain, but the disease can be triggered in susceptible patients by external factors such as viruses, drugs or herbal remedies. Drug induced liver injury with autoimmune features, also called DIAIH is marked by acute or chronic liver injury accompanied by the development of auto antibodies, a hepatocellular pattern of serum enzyme elevations, and liver biopsy features suggestive of idiopathic AIH [10-12].

Recently, it has been reported that at least 24 drugs, probably more, have been associated with autoimmune chronic hepatitis mimicking AIH, but more and more new agents are being implicated [10]. In our study, 1 ciprofloxacin, 1 levofloxacin, 3 amoxicillin, 2 metronidazole, 1 ornidazole, 2 NSAID (1 nimesulid, 1 dexketoprofen), 1 venlafaxine, 1 mianserin drug and drug combinations and a combined oral contraceptive plus natural drug combination were found responsible for DIAIH. In drug combinations (6 case), it is not certain whether one or both of the drugs were responsible for DIAIH. Licanta et al. [13] reported 12 patients of DIAIH [cases due to NSAID (4) nimesulid, 1 ketoprofen), 3 amoxicillin-clavunate, 1 ceftriaxon, 1 epigallocatechin gallate and 1 hpyericum perforatum-herbal drugs, and dimethoate -toxic agent]. Ersoz et al. [3] reported 13 cases of DIAIH due to ornidazole, 5 of whom recovered spontaneously. There are few case reports of DIAIH due to ciprofloxacin, levofloxacin and metronidazole [14-16] but no reported cases due to venlafaxin and miancerin.

In our cases of DIAIH, we found a bimodal age distribution (3 cases older than 50 and 6 cases between 19 and 31 years old) and female predominance (77%, 8). Björnsson et al. [4] reported 24 cases due to nitrofurontoin and minocyclin, 20 of whom were female (92%), Heurgue et al. [17] reported 82% (6 of 8 cases), Sugimoto et al. [18] reported 86% (6 of 7 cases), Ersöz et al. [3] reported 100% (all 8 cases) female predominance. Although the number of cases is not too enough, it seems that female sex can be a risk factor for DIAIH like idiopathic AIH.

The most important element in management of DIAIH is to recognize the possible role of the medication and discontinue it promptly. All of our patients had just discontinued drug(s) at the presentation or at the time of diagnosis.

DIAIH resembles idiopathic AIH, but generally resolves completely once the medication is withdrawn, although

recovery may be slow and lead to a limited course of corticosteroid therapy. Active therapy for AIH using corticosteroids is often used in cases where a medication is thought to be the cause, although without controlling medical evidence for efficacy. Nevertheless, corticosteroid therapy is appropriate if recovery does not start within 1 to 2 weeks of stopping the implicated agent nor if there is any evidence of hepatic failure, such as prolongation of prothrombin time, deepening jaundice, hepatic encephalopathy, and serum hypoalbuminemia with edema or ascites. An appropriate regimen would be prednisone (or its equivalent) in doses of 20 to 60 mg daily, decreasing the dose rapidly upon evidence of improvement with the goal to discontinue therapy completely within 3 to 6 months [19]. In our patients, 5 of 9 patients resolved spontaneously during follow ups, 4 of 9 patients needed immunosuppressive treatment at initial presentation during hospitalization, 3 of them have received only a short course (between 3-6 months) immunosuppressive treatment without any relapse during outpatient follow ups and one of them is still on immunosuppressive treatment.

Conclusion

Drug induced autoimmune liver disease is a poorly defined and under-reported the liver disorder, and, probably, an underestimated liver disease [10]. Although DIAIH may develop after a prolonged use of a drug, it seems that DIAIH can be presented with acute hepatitis of unknown etiology. Female sex seems to be a risk factor for DIAH. Treatment decisions should be given according to patient's clinical status and follow ups at acute presentations of DIAIH. There can be no treatment need, but, when needed generally a short course of immunosuppressive treatment can be sufficient without relapse opposed to idiopathic AIH.

Conflict of Interest

Yilmaz Bilgic, Cengiz Yilmaz, Nese Karadag, Yasir Furkan Cagin, Sami Akbulut, Yüksel Seckin, Orkide Kutlu, Oguzhan Yildirim, and Murat Harputluoglu declare that they have no conflict of interest.

References

- European Association for the Study of the Liver. EASL Clinical Practice Guidelines: Autoimmune hepatitis. J Hepatol 2015; 63: 971-1004.
- 2. Kapila N, Higa JT, Longhi MS, Robson SC. Autoimmune Hepatitis: Clinical Review with Insights into the Purinergic Mechanism of Disease. J Clin Transl Hepatol 2013; 1: 79-86.
- 3. Ersöz G, Vardar R, Akarca US, Tekın F, Yilmaz F, Günşar F, Karasu Z. Ornidazole-induced autoimmune hepatitis. Turk J Gastroenterol 2011; 22: 494-499.
- 4. Björnsson E, Talwalkar J, Treeprasertsuk S, Kamath PS, Takahashi N, Sanderson S, Neuhauser M, Lindor K. Druginduced autoimmune hepatitis: clinical characteristics and prognosis. Hepatol 2010; 51: 2040-2048.
- 5. deLemos AS, Foureau DM, Jacobs C, Ahrens W, Russo MW. Drug-induced liver injury with autoimmune features. Semin Liver Dis 2014; 34: 194-204.
- Johnson PJ, McFarlane IG. Meeting report: International Autoimmune Hepatitis Group. Hepatology 1993; 18: 998-1005.
- Alvarez F, Berg PA, Bianchi FB, Bianchi L, Burroughs AK, Cancado EL. International Autoimmune Hepatitis Group Report: review of criteria for diagnosis of autoimmune hepatitis. J Hepatol 1999; 31: 929-938.
- 8. Hennes EM, Zeniya M, Czaja AJ, Parés A, Dalekos GN. Simplified criteria for the diagnosis of autoimmune hepatitis. Hepatology 2008; 48: 169-176.
- 9. Ishak K, Baptista A, Bianchi L, Callea F, De Groote J. Histological grading and staging of chronic hepatitis. J Hepatol 1995; 22: 696-699.
- Castiella A, Zapata E, Lucena MI, Andrade RJ. Druginduced autoimmune liver disease: A diagnostic dilemma of an increasingly reported disease. World J Hepatol 2014; 6: 160-168
- 11. Watkins PB, Seeff LB. Drug-induced liver injury: summary of a single topic clinical research conference. Hepatol 2006; 43: 618-631.

- 12. Liu ZX, Kaplowitz N. Immune-mediated drug-induced liver disease. Clin Liver Dis 2002; 6: 755-774.
- 13. Licata A, Maida M, Cabibi D, Butera G, Macaluso FS. Clinical features and outcomes of patients with druginduced autoimmune hepatitis: a retrospective cohort study. Dig Liver Dis 2014; 46: 1116-1120.
- 14. Anty R, Hastier P, Saint-Paul MC, Tran A. Unusual evolution of ciprofloxacin-induced hepatitis revealing a possible link with IgG4-associated autoimmune hepatitis. Dig Liver Dis. 2011; 43: 922-923.
- 15. García Juárez I, Miquel R, Forns X, Bruguera M. Levofloxacin-induced autoimmune hepatitis. Description of a case. Gastroenterol Hepatol. 2014; 37: 46-48.
- 16. Kancherla D, Gajendran M, Vallabhaneni P, Vipperla K. Metronidazole induced liver injury: a rare immune mediated drug reaction. Case Rep Gastrointest Med 2013; 2013: 568193.
- 17. Heurgué A, Bernard-Chabert B, Diebold M, Vitry F, Louvet H, Geoffroy P. Drug-induced autoimmune hepatitis: a frequent disorder. Gut 2007; 56: A271.
- 18. Sugimoto K, Ito T, Yamamoto N, Shiraki K. Seven cases of autoimmune hepatitis that developed after drug-induced liver injury. Hepatology. 2011; 54: 1892-1893.
- 19. http://livertox.nih.gov/Phenotypes auto.html

*Correspondence to:

Yilmaz Bilgic

Department of Gastroenterology

Faculty of Medicine

Malatya Inonu University

Malatya, Turkey