Intramural aortic hematoma as a cause of chest pain.

Azahara Fernández Carbonell^{1*}, Alados Arboledas Pedro¹, Rodríguez Guerrero Enrique², Muñoz Carvajal Ignacio¹

¹Cardiovascular Surgery Service, Reina Sofia University Hospital Córdoba, Spain

²Department of Family and Community Medicine, C.S. Lucena, Córdoba, Spain

Accepted on Sept 28, 2018

Clinical Image

Intramural aortic hematoma is included within the acute aortic syndrome, along with aortic dissection and arteriosclerotic penetrating ulcer. We present the case of a 62-year-old patient who began with a chest pain clinic that did not respond to the usual analgesia, and who was subsequently operated on by an intramural aortic hematoma, after the diagnosis by CT and echocardiography (Figure 1).

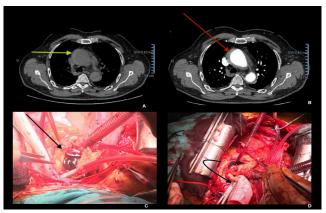

Figure 1. A) Thoracic computed tomography (CT) without contrast. Hyperdensa image in the shape of a crescent that surrounds the anterior circumference of the ascending aorta; B) Thoracic CTA. Intramural hematoma of the ascending aorta; C) Surgical field showing an intramural hematoma of ascending aorta; D) Surgical treatment by replacement with prosthetic tube.

*Correspondence to:

Azahara Fernández Carbonell

Cardiovascular Surgery Service,

Reina Sofia University Hospital Córdoba,

Spain

Tel: +34 662194496

E-mail: azasa89@hotmail.com