

Otolaryngology online journal

Volume 2 Issue 3 2012

ISSN 2250-0359

Actinomycosis and aspergillosis in the nose of a diabetic: A case report

¹Meenu Khurana Cherian^{1*}, Rajarajeswari²

¹Department of ENT, Gulf Medical College Hospital and Research Centre, Ajman, UAE;

²Department of Pathology, ³Department of Medicine, Pondicherry Institute of Medical Sciences, Pondicherry, India.

*Presenting Author

Corresponding Author

Dr. Meenu Cherian
Department of ENT
Gulf Medical College Hospital & Research Centre
Ajman, UAE.

Email Id: researchdivision@gmu.ac.ae

Phone: +971 67431333 Fax: +971 67431222 ABSTRACT

This is a rare case of an elderly diabetic with a short duration of nasal discharge and

obstruction due to an infection of actinomycosis and aspergillosis on the inferior turbinate

and floor of the nose.

Keywords: nose, turbinate, Actinomycosis, Aspergillosis, diabetes

INTRODUCTION

Actinomycosis of the nose and turbinate is extremely rare¹, and a combined infection

with aspergillus is even more so². The possible cause for this condition is discussed. The

management of the particular patient is described.

CASE REPORT

An 80 year old physician, a diabetic on treatment, was admitted with a productive cough

of two weeks' duration. The patient had earlier undergone aortic valve replacement on

two occasions and coronary artery bypass grafting. Five months ago he suffered a left

basal ganglia infarct and was on regular physiotherapy for the resulting hemiplegia.

Suspecting microaspiration the chest physician started the patient on Levofloxacin 500

mg. Two days later he complained of nasal obstruction and purulent discharge. This

persisted even after completion of the antibiotic course. A diagnostic nasal endoscopy

was performed which showed yellow colored debris and discharge on the floor of the

nose and adjacent inferior turbinate on the right. The rest of the nose was normal. The

discharge was subjected to microbiological examination which showed 1-2

www.jorl.net

polymorphs/HP field with occasional Gram positive bacilli and cocci. There was no growth on culture.

A week later the nasal endoscopy was repeated as the patients problem persisted. A thick encrusted plaque was found on the posterior part of the medial surface of the inferior turbinate and on the adjacent floor of the nose. This showed granules which were bright yellow in colour. On removing the crusts there was bleeding from the underlying mucosa. The particular colour of the lesion led us to suspect actinomycosis, and the material was sent for histopathological examination. The biopsy was reported as actinomycosis and aspergillosis. The patient was then treated with oral Penicillin for 3 months and Itraconazole for one month after all the mucosal lesions were removed endoscopically from the nose.

DISCUSSION

Actinomycosis involving the nasal cavity is extremely rare¹. Actinomyces sp. are a common commensal in the oral cavity, rectum and vagina. Infections caused by this organism are due to penetrating injury and immunocompromised states. Actinomyces are microaerophilic and these infections are generally deep giving rise to abscesses and osteomyelitis. Cervicofacial infections manifest commonly as odontogenic infections and rarely sinusitis and a nasopharyngeal mass. This patient had suffered a cerebrovascular accident a few months earlier and the mucosal trauma associated with a nasogastric tube may be the cause for the actinomycotic infection. A mixed infection of actinomycosis and aspergillosis has only been reported in the lung³. Aspergillus in the nose and paranasal

sinuses manifests as AFRS, invasive or non-invasive granulomatous infection. In this particular case it is likely that the actinomycosis was the primary infection and the fungal infection secondary to the antibiotic therapy. Isolated Actinomycosis and actinomycosis along with a fungal infection are rare in the nose and paranasal sinuses. Both can present as a granular mass, a discharging sinus or similar to osteomyelitis.

CONCLUSION

In our case only debris and a plaque were visible. It is difficult to differentiate the two conditions clinically⁴. A history of concomitant dental infection in a diabetic or immunocompromised patient is usually present⁵. In our case an indwelling nasogastric tube causing trauma to the nasal mucosa in a diabetic was probably the cause. Even though fine needle aspiration cytology plays some role in the diagnosis of actinomycosis in a granular mass⁶, the diagnosis is confirmed only on histopathology.

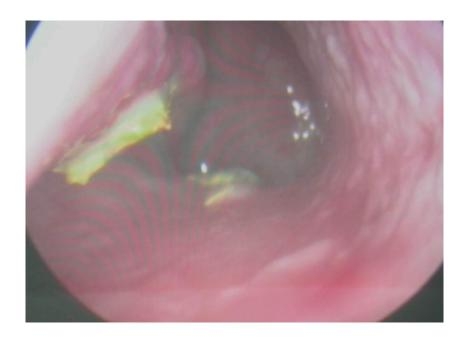

Figure 1. Endoscopic view of a thick encrusted plaque seen in the posterior part of the medial surface of the inferior turbinate and on the adjacent floor of the nose

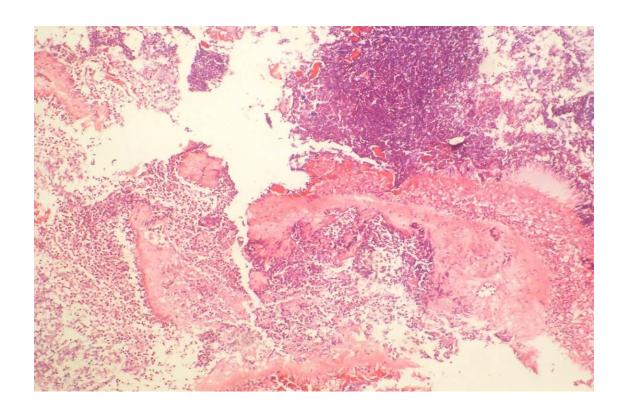

Figure 2. The section shows multiple actinomycotic colonies charecterized by radiating filaments with the periphery showing eosinophilic Splendore-Hoeppli reaction. These are surrounded by an abscess with acute on chronic inflammatory infiltrate. Embedded in the abscess are aspergillus colonies, the fungal filaments show septate hyphae and branching at acute angles. Fruiting bodies are also seen (Heamtoxylin & Eosin stain-100x)

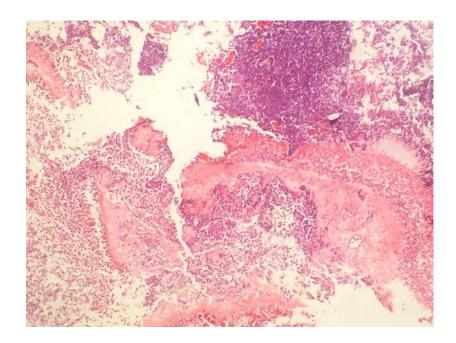

Figure 3. [H&E 400X]

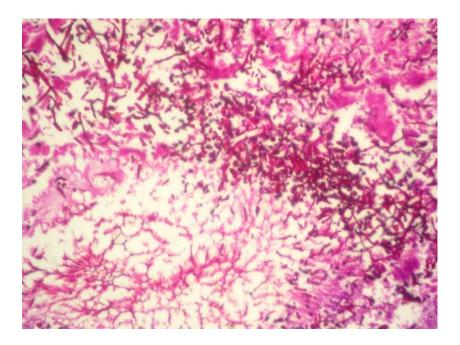

Figure 4. Section shows actinomycotic colonies sorrounded by aspergillus colonies (Periodic Acid Schiff stain 400x)

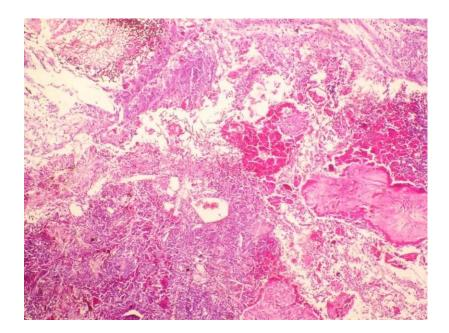

Figure 5. (PAS stain 100X)

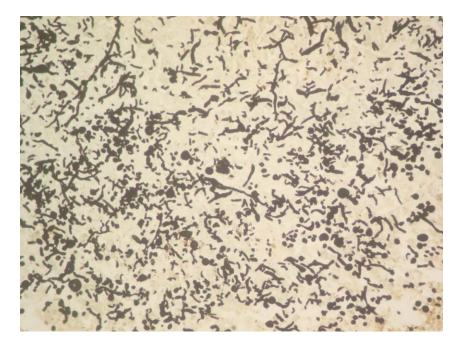

Figure 6. Section shows aspergillus colonies with septate hyphae, branching at acute angles. Some fruiting bodies are also seen (Gomori Methanamine silver Stain 400x)

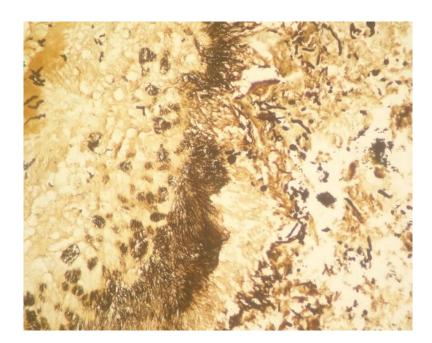

Figure 7. Section shows actinomycotic colonies along with aspergillus colonies (Gomori Methanamine silver Stain 100x)

References

- 1. Ozcan C, Talas D, Görür K, et al. Actinomycosis of the middle turbinate: an unusual cause of nasal obstruction. Eur Arch Otorhinolaryngol 2005;262(5):412-5.
- 2. Huang CW, Lee MA, Lu RH, et al. A case of pulmonary aspergilloma and actinomycosis. J MJ Med Microbiol 2011;60(4):543-6.
- 3. Hiroyoshi T, Shunsuke E, Kohzo S, et al. Endobronchial aspergillosis and actinomycosis associated with broncholithiasis. Eur J Cardiothorac Surg 2007;31:1144-1146.
- 4. Bhatia PL, Obafunwa JO. Rare infections of nose and paranasal sinuses.

 Trop Geogr Med 1990;42(3):289-93.
- Weston V. Microorganisms. In, Gleeson M, Browning GG, Burton MJ, et al. (ed). Scott-Brown's Otorhinolaryngology: Head and Neck surgery, 7th ed. London, Hodder and Arnold 2008;195-203.
- 6. Gupta N, Kaur J, Srinivasan R, et al. Fine needle aspiration cytology in lesions of the nose, nasal cavity and paranasal sinuses. Acta Cytol 2011;55(2):135-41.